Dental Attention

Mandible (lower)

Maxilla (upper)



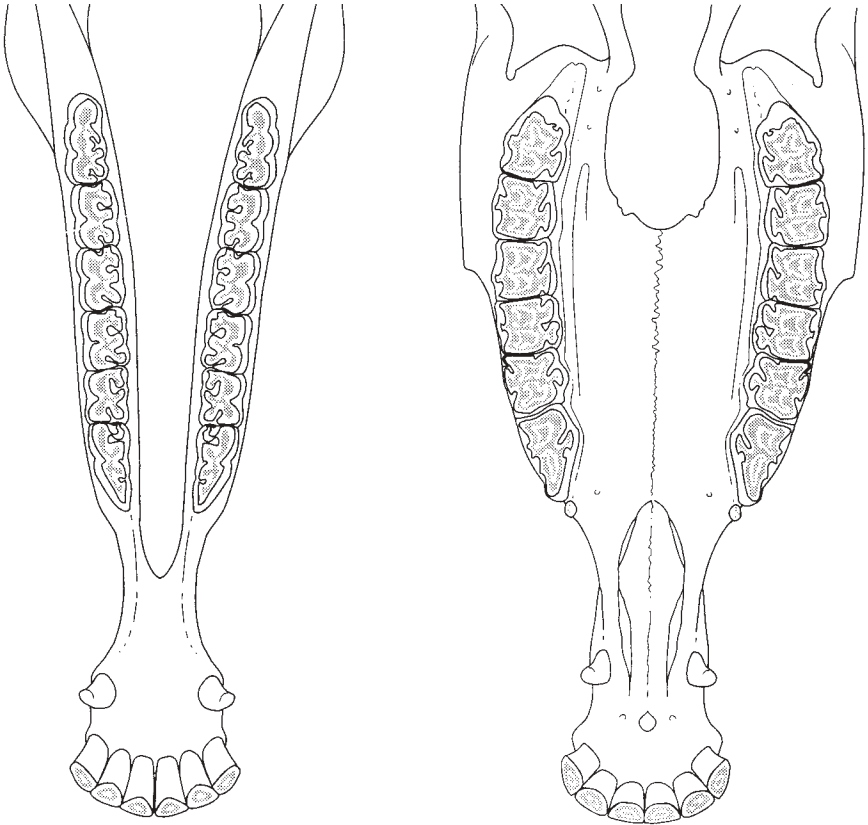

**Teeth diagram provided by Peter Graney,
Australian Equine Dental Services**